ModernMedicine

ModernMedicine Community

ModernMedicine

Enter your keyword ModernMedicine Recommended Medical Sites

Welcome back, Dr. Chang

Clinical Perspectives

Business Perspectives

Patient Care

Learning Community **Products**

About Us

Edit Your Profile / Log Out

HOT TOPICS: Cardiometabolic Disorders & Weight · Liability & Risk Management · Health Care IT RSS Feeds

FDA adds warning to tamsulosin labeling

New information meant to alert patients and physicians about risks with cataract surgery

Publish date: Jan 1, 2006 By: Cheryl Guttman

Email | Print | Share | Save | License







Chicago—This past October, the FDA issued a labeling change for the drug tamsulosin HCI (Flomax, Boehringer Ingelheim) warning of the possibility of intraoperative floppy iris syndrome (IFIS), stating "The patient's ophthalmologist should be prepared for possible modifications to their surgical technique."

That labeling change comes as the result of the astute observations and studies conducted by John R. Campbell, MD, and David F. Chang, MD, who postulated there was a connection between IFIS and tamsulosin and

Dr. Chang did not indicate anythen confirmed that association in retrospective and prospective clinical financial interest in any of the products mentioned. Phone: trials. 650/948-9123 E-mail

dceye@earthlink.net Tamsulosin, an alpha-1 blocker, is the most commonly prescribed medication for treating benign prostatic hyperplasia (BPH). By relaxing the smooth muscle in the bladder neck and prostate, the patient's urinary outflow symptoms are improved. Boehringer Ingelheim, the manufacturer, also sent a "dear doctor" letter to every ophthalmologist, urologist, and primary-care physician notifying them about IFIS.

Patients at risk

"Awareness of this new syndrome and identification of patients at risk is important because it allows surgeons to undertake appropriate small-pupil management strategies," explained Dr. Chang. "IFIS has been associated with a high rate of posterior capsule rupture when the surgeon did not anticipate it. Now, by eliciting a history of alpha-blocker use, cataract surgeons can predict in advance when this problem may occur," said Dr. Chang, clinical professor at the University of California, San Francisco. Dr. Chang spoke about IFIS in the Spotlight on Cataract Surgery 2005 session held during the annual meeting of the American Academy of Ophthalmology in Chicago.

The condition is characterized by the clinical triad of billowing and floppiness of the iris in response to normal irrigation currents in the anterior chamber, repeated iris prolapse to the incisions, and progressive miosis. In many cases, the pupil dilates poorly preoperatively.

Dr. Chang credited Dr. Campbell with first suspecting tamsulosin as a cause for IFIS. To investigate that link further, Dr. Campbell undertook a retrospective study reviewing cataract surgery cases that he and his partner had performed during the previous year. In reviewing the operative reports for 706 eyes (511 patients), a floppy iris was identified as occurring in 16 eyes (2.3%) of 10 (2.0%) patients, all of whom were taking tamsulosin. Another six patients were found to have been taking tamsulosin without any mention of floppy iris in the operative report. Other systemic alpha-1 blockers, including terazosin HCl (Hytrin, Abbott), doxazosin mesylate (Cardura, Pfizer), and prazosin HCl (Minipres, Pfizer), were being used by 11 patients, but none of them were recorded as having a floppy iris.

Characterizing the syndrome

In his attempt to characterize the features, incidence, and causes of IFIS, Dr. Chang undertook a prospective study of 900 consecutive eyes of 741 cataract patients whom he operated on while being masked to each individual's medication history. In that series, IFIS also occurred in

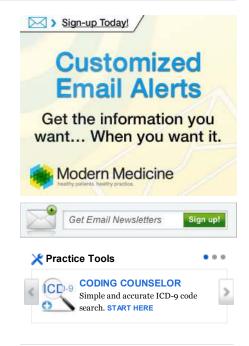

POPULAR ARTICLES

Weight-based dosing: Extended-release minocycline efficient, predictable

FDA warns Allergan on Aczone promotion

Exit Accutane: Derms' reactions mixed as Roche pulls long-standing remedy

Gaining control: Birth control pills, spironolactone first-line treatments for hormonal acne

Getting to the root: Look below the surface for cause of hyperandrogenetic symptoms

MORE POPULAR ARTICLES

Featured Jobs	
	More Job

SPONSORED MEDIA

OTLA Video Player

Multimedia: Why Patients Considering an IUC May Say YES to ParaGard

sponsored multimediaPromiseb A non steroidal topical cream for managing seborrheic dermatitis

MORE MEDIA

03.12.2009 14:36 1 of 3

about 2% of cases whether considering the number of eyes (21/900; 2.3%) or patients (16/741; 2.2%). Of the 16 affected patients, 15 were found to have a history of current or prior tamsulosin use. Among the 725 patients who did not manifest IFIS, none had a history of tamsulosin treatment.

Importantly, a relatively high risk for posterior capsule (PC) rupture was also identified. In Dr. Campbell's study, the PC rupture rate was 12.5% among the 16 cases of IFIS. No posterior capsular ruptures occurred in Dr. Chang's series, but he noted that two of the patients with IFIS had a history of PC rupture in the fellow eye operated on previously at another center. Drs. Chang and Campbell's companion studies were published in the April 2005 issue of the *Journal of Cataract and Refractive Surgery* [Chang DF, Campbell JR. Intraoperative floppy iris syndrome associated with tamsulosin (Flomax). J Cataract Refract Surg 2005;31:664-673].

1	2	3	Next »
---	---	---	--------

POST A COMMENT

Please complete the form below to post your com	nment.		
Bold = Required			
Email Address	Your email address will NOT be published. appears with your comment		
Display Name			
City	No		
State			
Country			
Remember me: Yes No			
Comment read our	privacy policy		
Submit Now >> LATEST PRACTICE NEWS	LATEST DRUG NEWS		
EALEST HAS HOL NEWS	EATEST BROOKENS		
ural Residents More Likely to Have Total Joint	Cetuximab Linked to Resection of Liver Metastas		
eplacement	H1N1 Influenza Rates Drop in Many States		
ninsured Show Higher Risk for Death Following auma	Zegerid OTC Approved for Frequent Heartburn		
edicaid Enrollment Common Among Overdose	Observing Antiretroviral Therapy Yields Little Benefit		
ninsured Children May Be More Likely to Die ir ie Hospital	Morphologic Changes Gauge Liver Cancer Therap Response		
NS: Web Surfing Linked to Brain Function in Oldults	lder → More		
→More			

Clinical Perspectives	Business Perspectives	Popular Topics	
Acne	Coding Counselor	CME/CE	
Adolescent Medicine	Liability & Risk Management	Coding Counselor	
Allergy & Immunology	Health Care Information	eNewsletters	
Alzheimer's Disease	Technology	Patient Education Center	
Asthma	Practice Management	Blogs	
ВРН	Business Operations	Discussions	
Breast Cancer	Human Resources	ModernMedicine Radio	
Cardiology	Health Law & Policy	Syndication	



Modern Medicine Bringing together Advanstar's trusted healthcare journals along with powerful tools, resource, decision support and advisory functions

2 of 3 03.12.2009 14:36

Home | About Us | ModernMedicine Team | Editorial and Advertising Policy | Our Publications | Terms & Conditions | Contact Us | Medical News | Medical Articles | CME Center | Patient Education | Practice Management | All Content | Privacy Policy | Terms of Use | Linking and RSS Policy

© 2009 Advanstar Communications, Inc. All rights reserved. Reproduction in whole or in part is prohibited. Please send any technical comments or questions to our webmaster.

3 of 3 03.12.2009 14:36